

CORRECTION

Open Access



Correction to: Assessment of a virtual reality temporal bone surgical simulator: a national face and content validity study

Evan C. Compton¹, Sumit K. Agrawal^{2,3}, Hanif M. Ladak^{2,3,7}, Sonny Chan⁴, Monica Hoy¹, Steven C. Nakoneshny⁵, Lauren Siegel², Joseph C. Dort^{1,5*†} and Justin T. Lui^{6†}

Correction to: J Otolaryngol Head Neck Surg

<https://doi.org/10.1186/s40463-020-00411-y>

Following publication of the original article [1], the authors identified incorrect ordering and incorrect files being used for Figs. 1, 2 and 3.

The correct Figs. 1, 2 and 3 have been included in this Correction, and the original article has been corrected.

Author details

¹Section of Otolaryngology–Head and Neck Surgery, Department of Surgery, Cumming School of Medicine, University of Calgary, Calgary, Alberta, Canada.

²Department of Otolaryngology–Head and Neck Surgery, Western University, London, Ontario, Canada. ³Department of Electrical and Computer Engineering, Western University, London, Ontario, Canada. ⁴Department of Computer Sciences, University of Calgary, Calgary, Alberta, Canada. ⁵Ohlson Research Initiative, Arnie Charbonneau Cancer Institute, Cumming School of Medicine, University of Calgary, 3280 Hospital Dr. NW, Calgary, AB T2N 4Z6, Canada. ⁶Department of Otolaryngology–Head and Neck Surgery, University of Toronto, Toronto, Ontario, Canada. ⁷Department of Medical Biophysics, Western University, London, Ontario, Canada.

Published online: 22 April 2020

Reference

1. Compton EC, Agrawal SK, Ladak HM, Chan S, Hoy M, Nakoneshny SC, Siegel L, Dort JC, Lui JT. Assessment of a virtual reality temporal bone surgical simulator: a national face and content validity study. *J Otolaryngol Head Neck Surg.* 2020;49:17 <https://doi.org/10.1186/s40463-020-00411-y>.

The original article can be found online at <https://doi.org/10.1186/s40463-020-00411-y>.

* Correspondence: jdort@ucalgary.ca

†Joseph C. Dort and Justin T. Lui are co-senior authors

¹Section of Otolaryngology–Head and Neck Surgery, Department of Surgery, Cumming School of Medicine, University of Calgary, Calgary, Alberta, Canada

⁵Ohlson Research Initiative, Arnie Charbonneau Cancer Institute, Cumming School of Medicine, University of Calgary, 3280 Hospital Dr. NW, Calgary, AB T2N 4Z6, Canada

Full list of author information is available at the end of the article



© The Author(s). 2020 **Open Access** This article is licensed under a Creative Commons Attribution 4.0 International License, which permits use, sharing, adaptation, distribution and reproduction in any medium or format, as long as you give appropriate credit to the original author(s) and the source, provide a link to the Creative Commons licence, and indicate if changes were made. The images or other third party material in this article are included in the article's Creative Commons licence, unless indicated otherwise in a credit line to the material. If material is not included in the article's Creative Commons licence and your intended use is not permitted by statutory regulation or exceeds the permitted use, you will need to obtain permission directly from the copyright holder. To view a copy of this licence, visit <http://creativecommons.org/licenses/by/4.0/>. The Creative Commons Public Domain Dedication waiver (<http://creativecommons.org/publicdomain/zero/1.0/>) applies to the data made available in this article, unless otherwise stated in a credit line to the data.



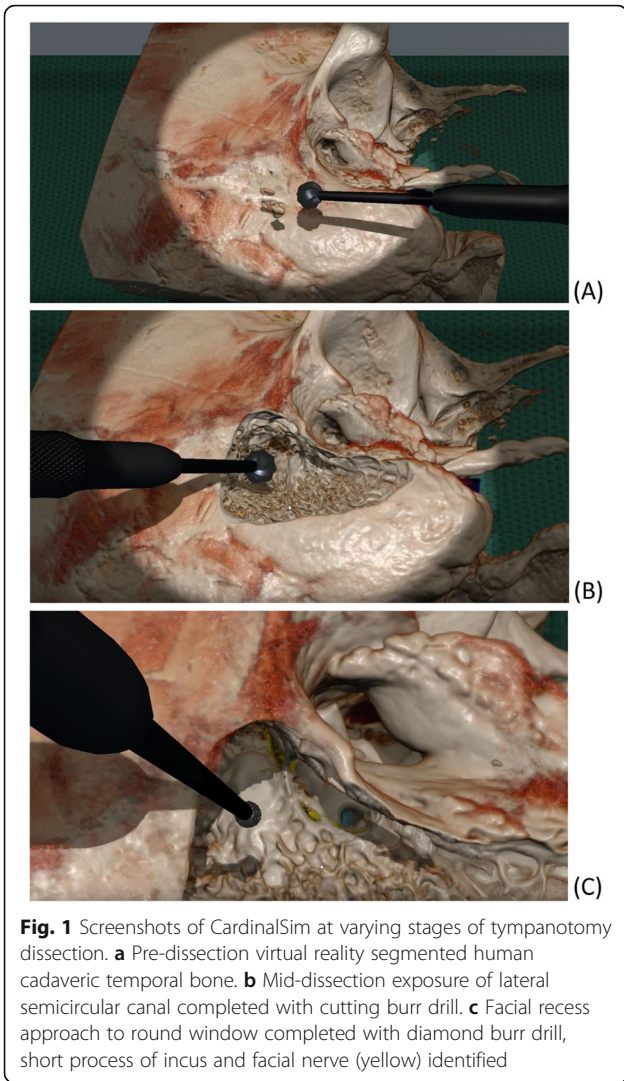

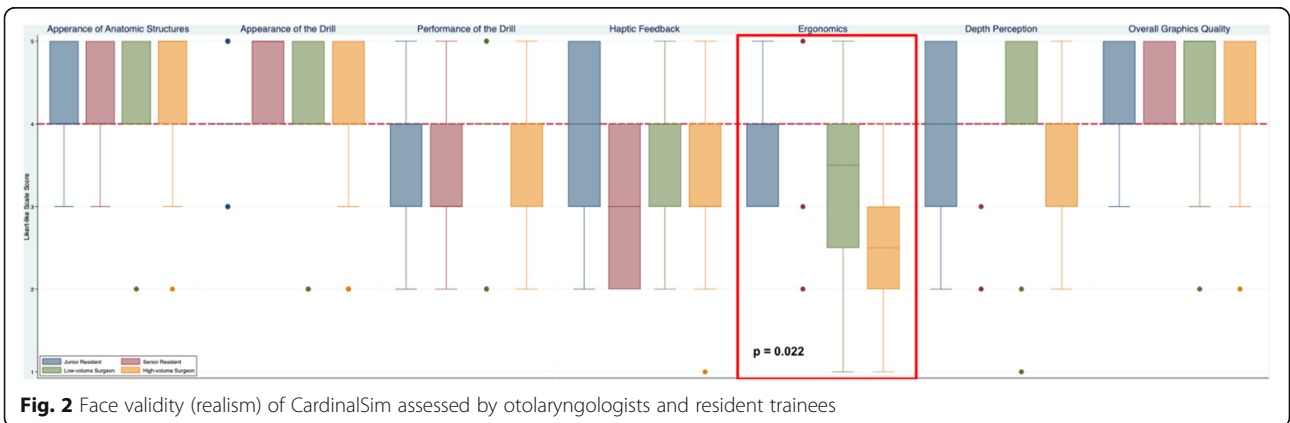

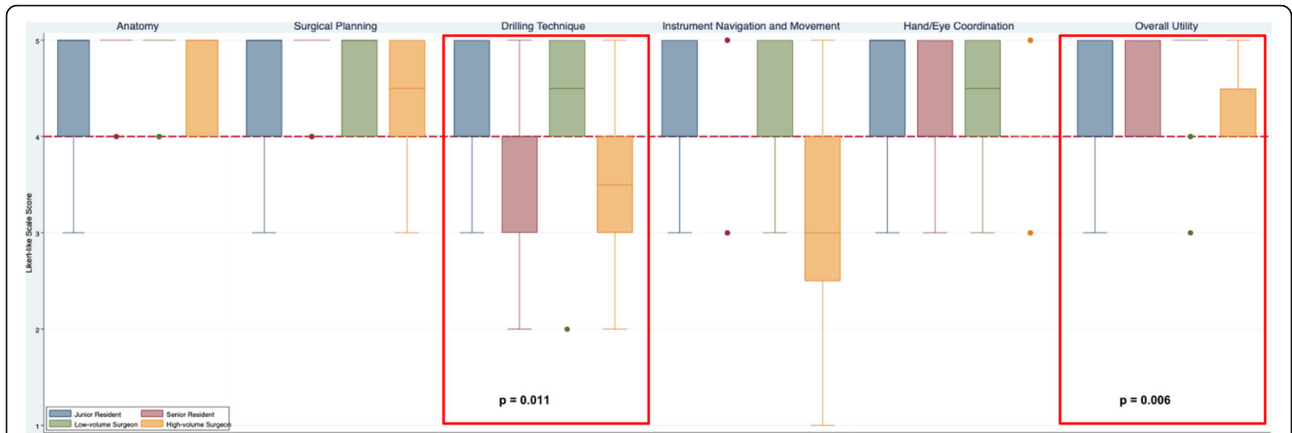

Fig. 3 Content validity of CardinalSim assessed by otolaryngologists and resident trainees